El esqueleto humano

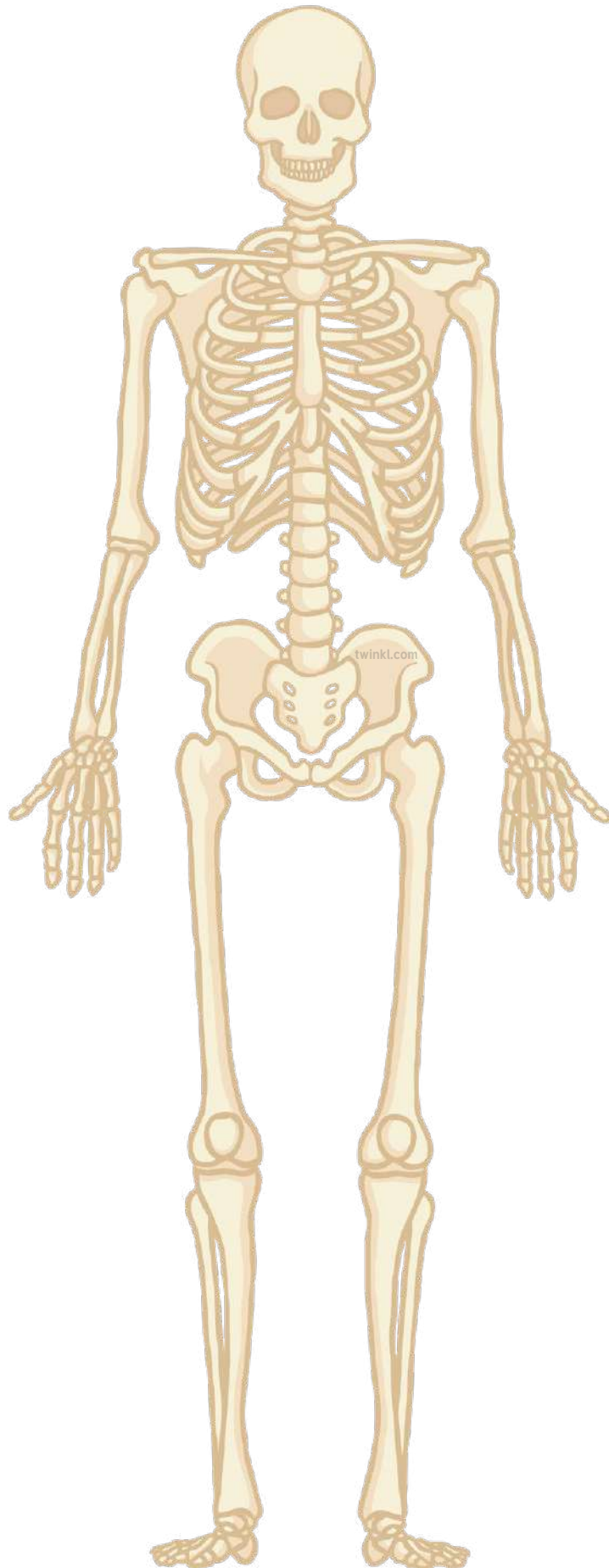

Los músculos

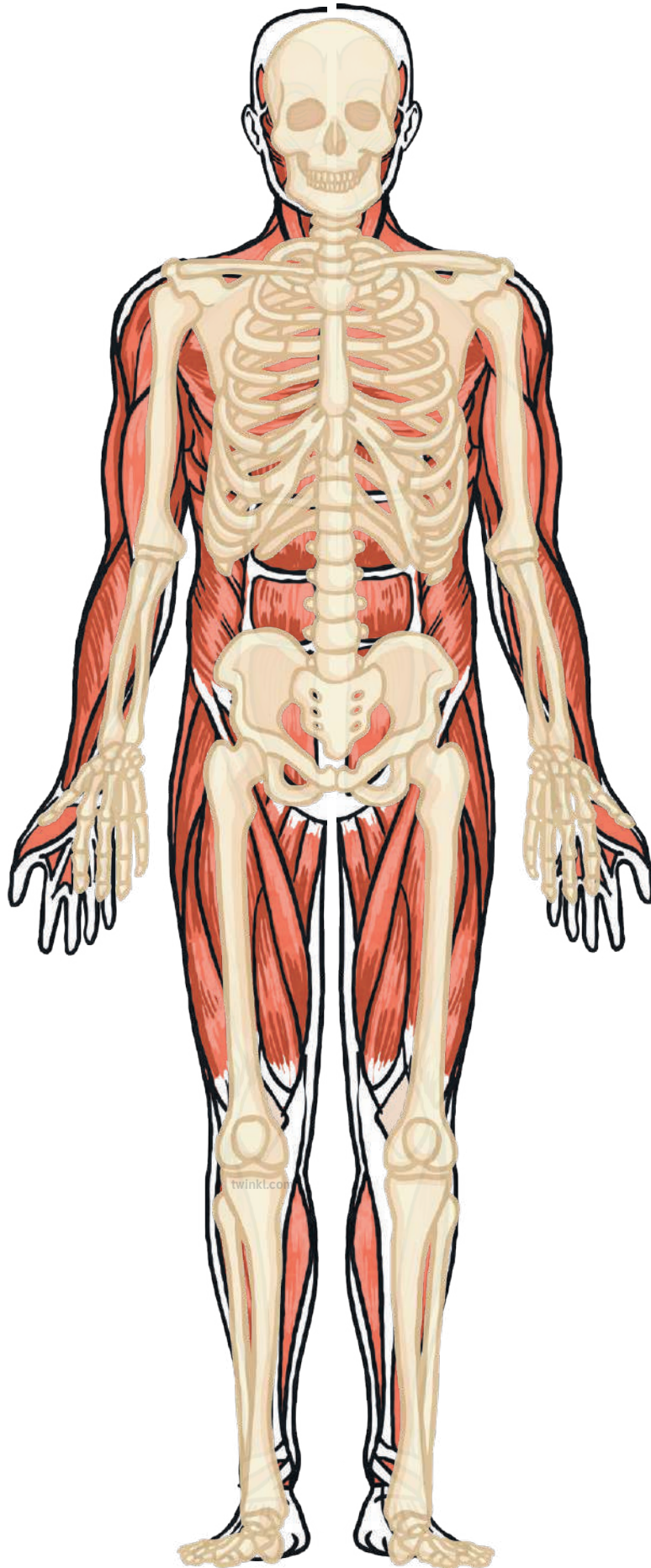

fémur derecho e izquierdo





tibia y peroné
derecho e izquierdo



húmero derecho
e izquierdo

pelvis

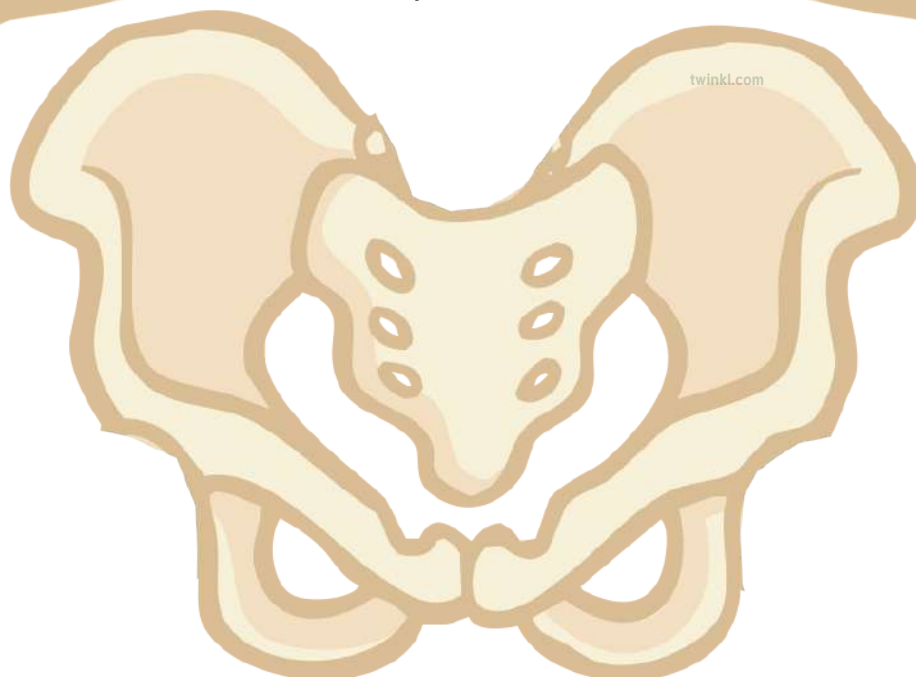

caja torácica

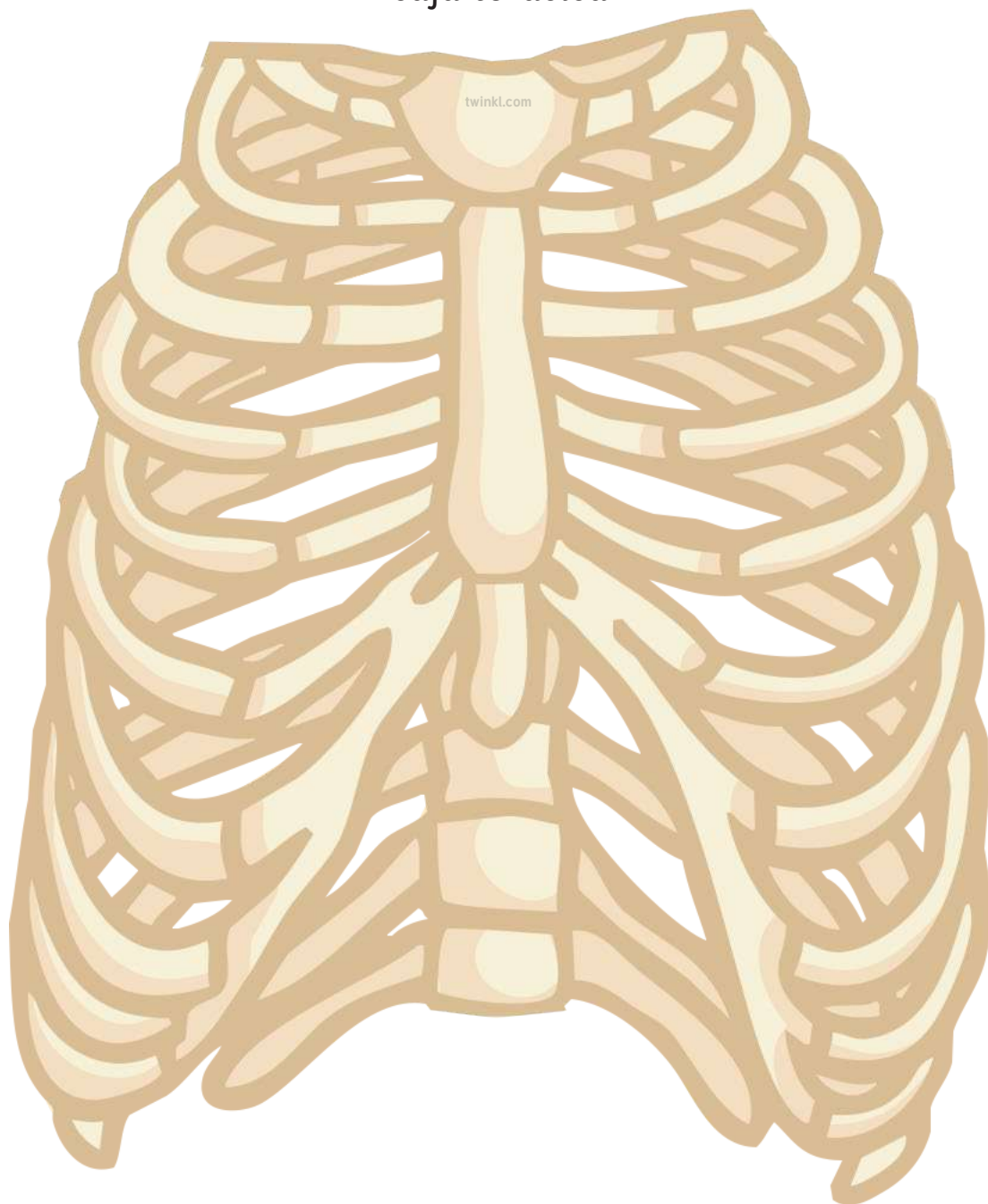

pie derecho e izquierdo

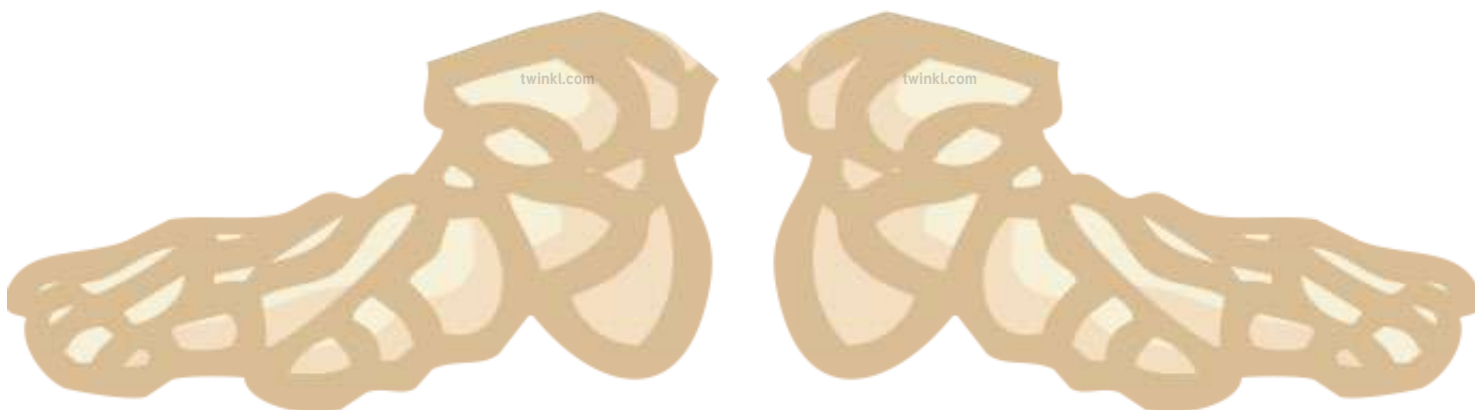

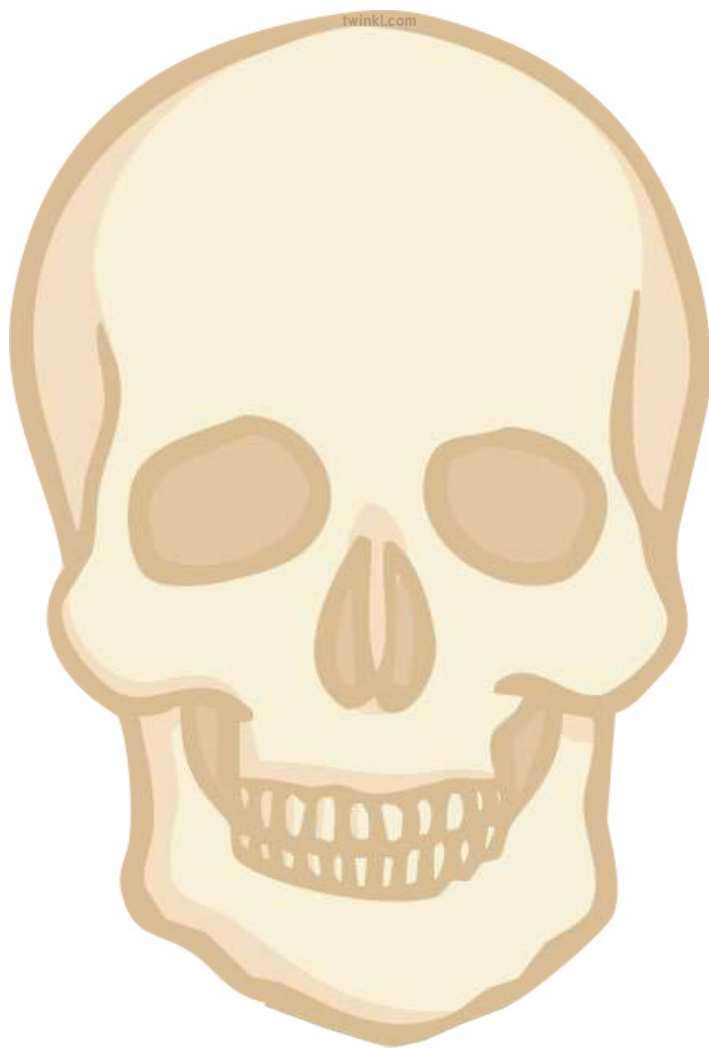

cráneo



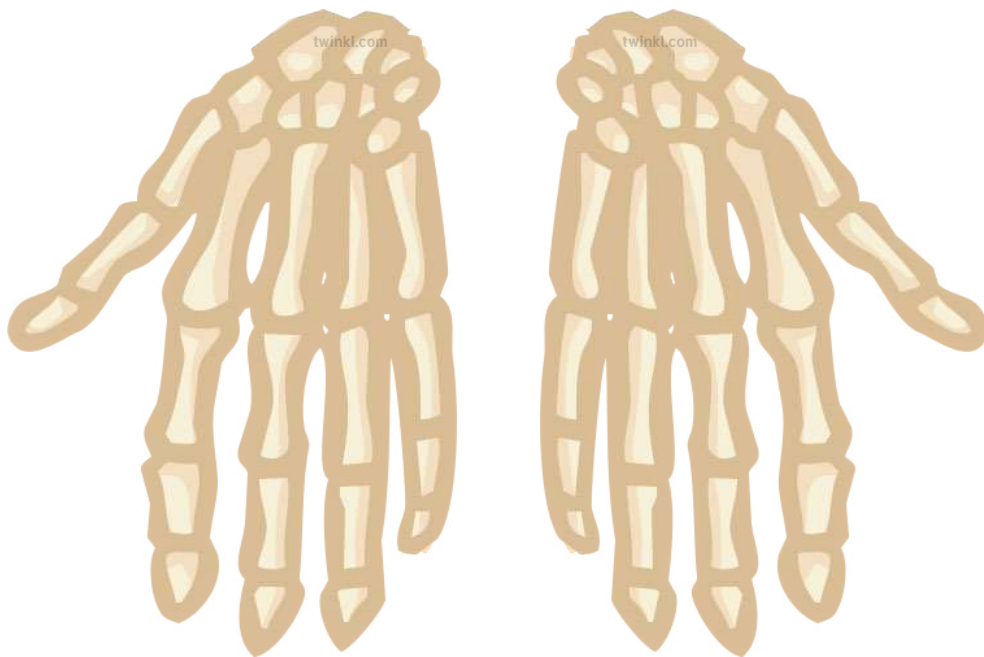

mano derecha e izquierda



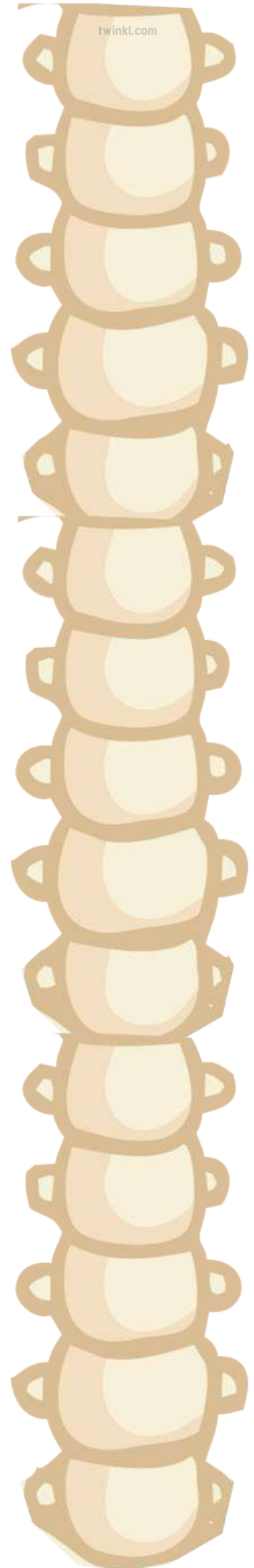

columna vertebral



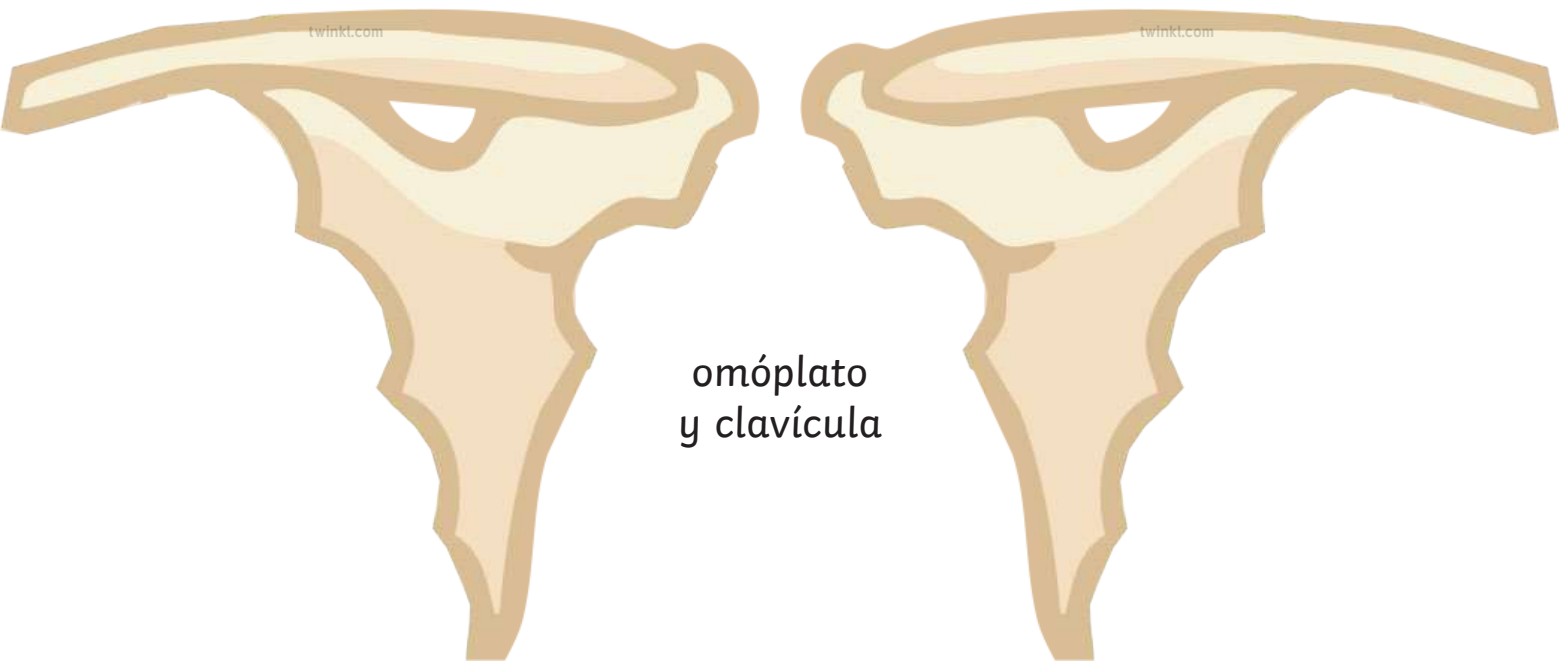

omóplato
y clavícula



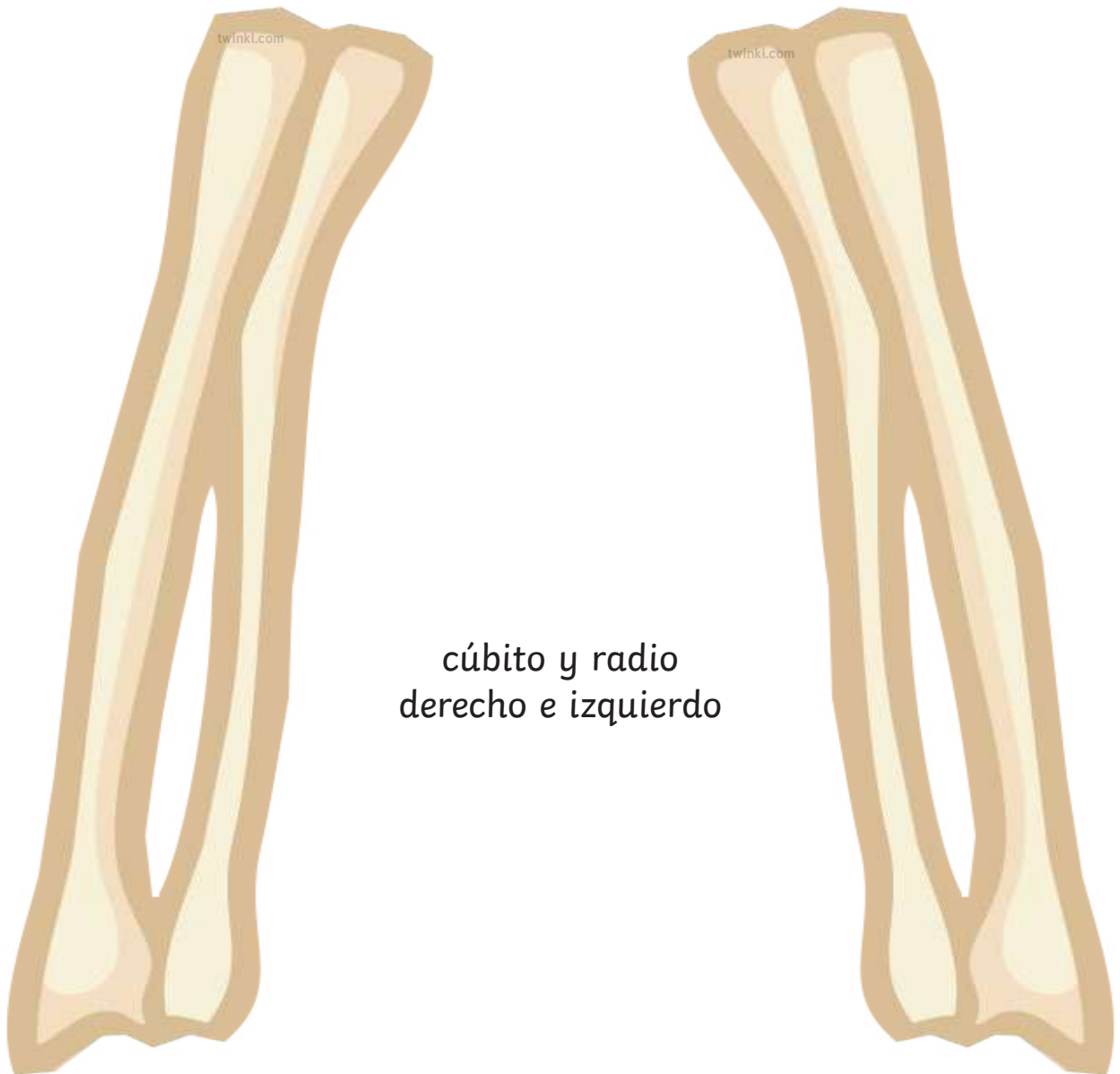

cúbito y radio
derecho e izquierdo



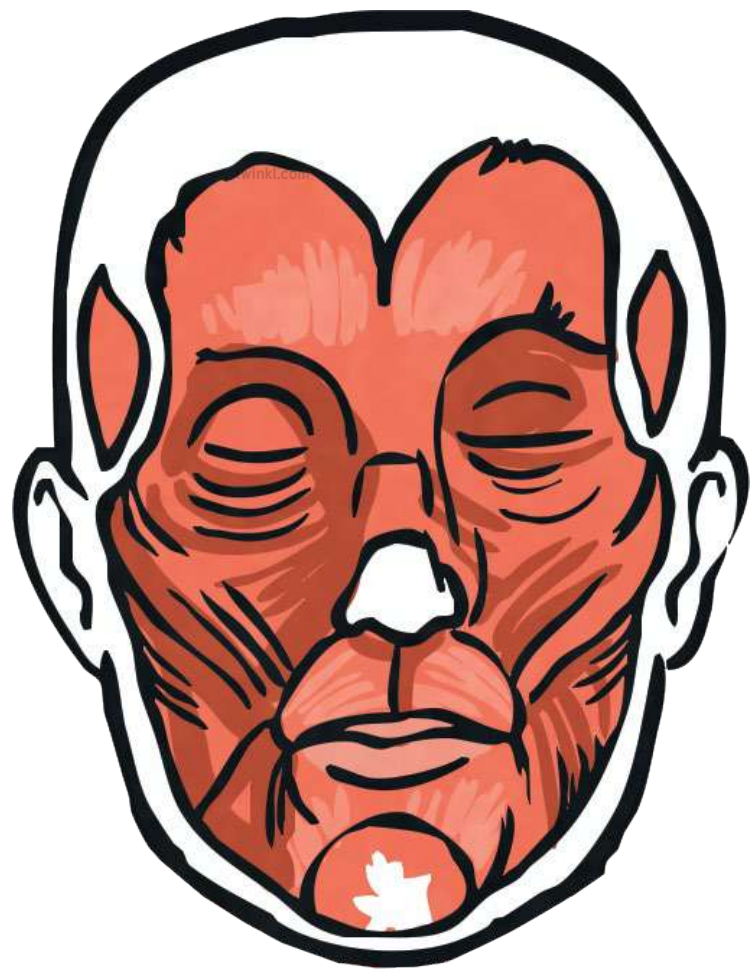

músculos faciales



deltoides derecho
e izquierdo



trapecio



manos



músculos pectorales

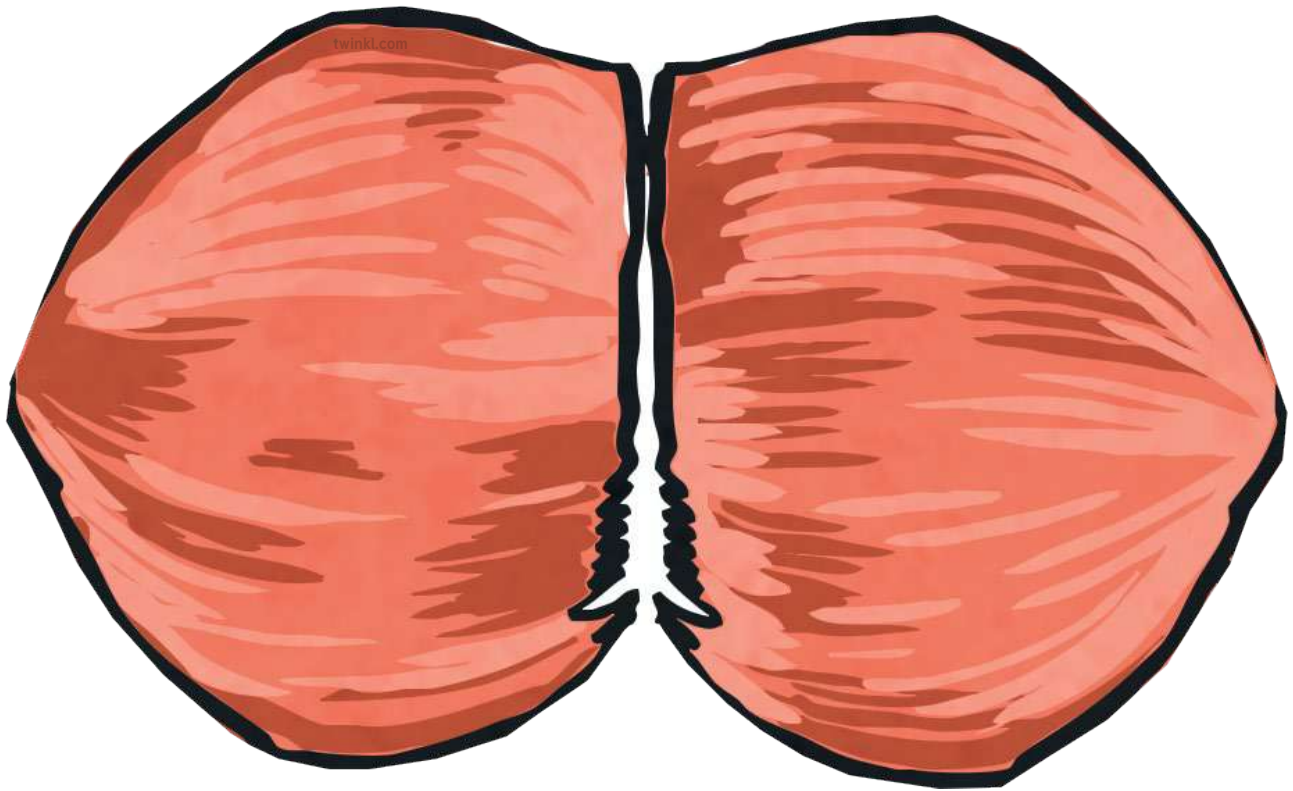

bíceps derecho
e izquierdo



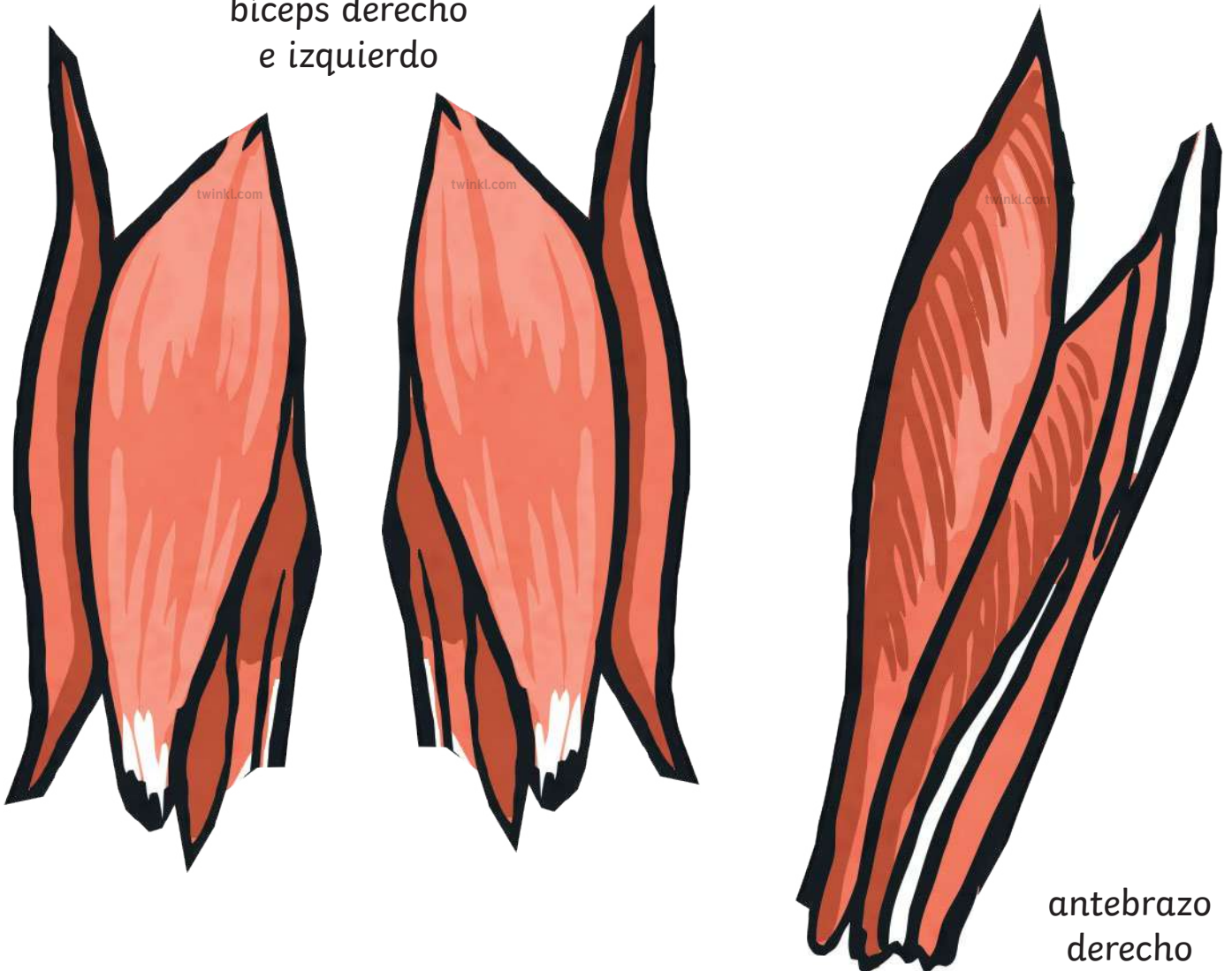

antebrazo
derecho

músculos
abdominales



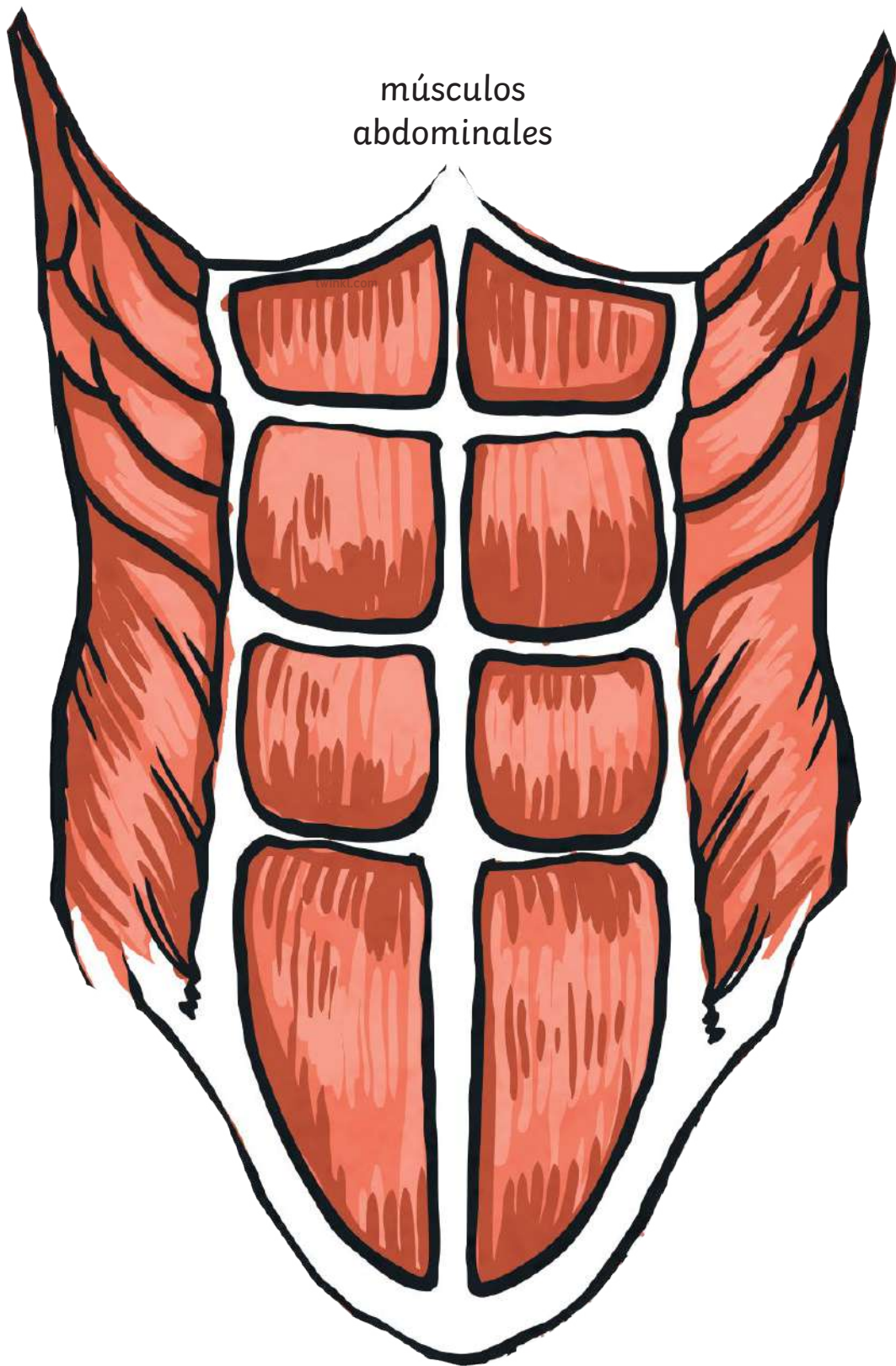

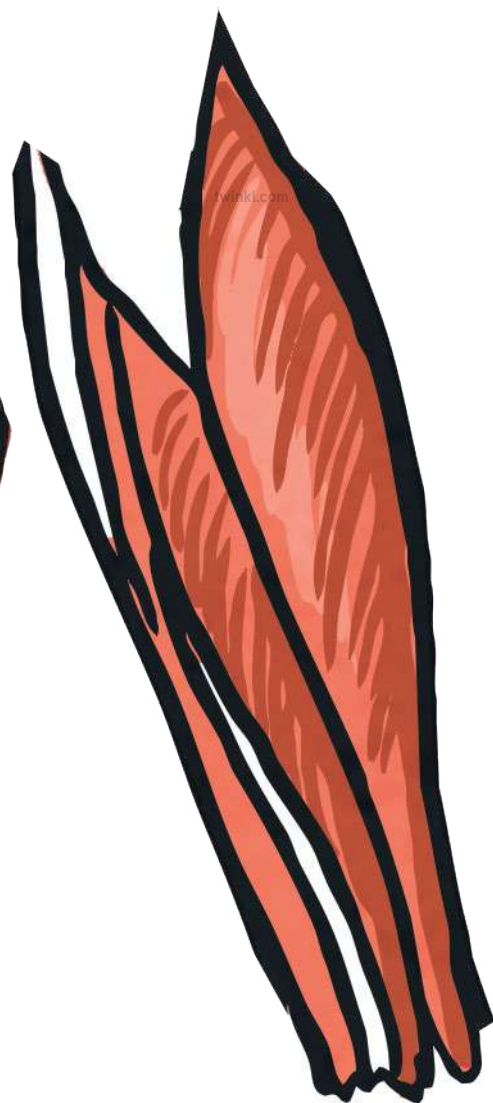

antebrazo izquierdo

cuádriceps derecho
e izquierdo



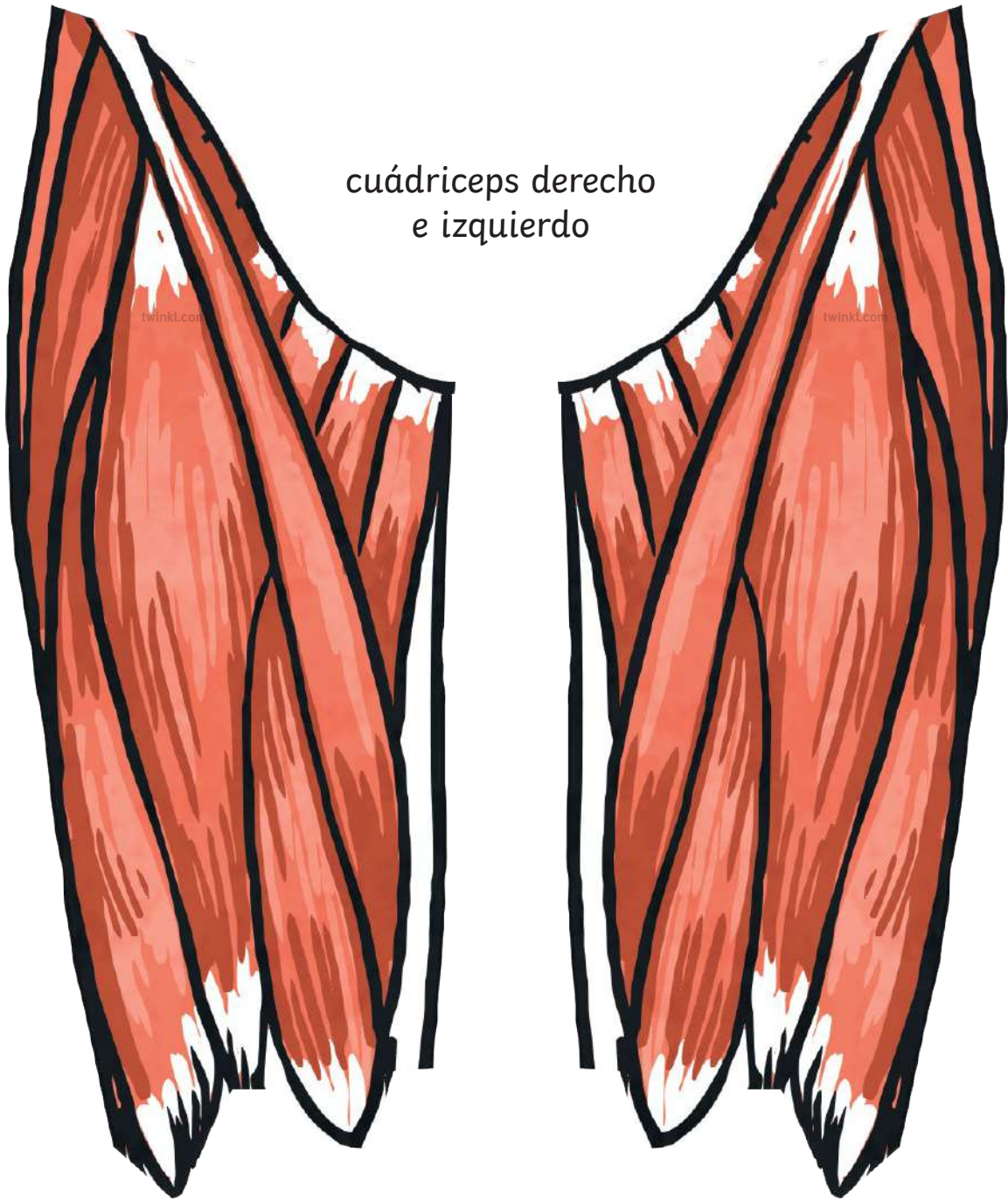

sóleo derecho
e izquierdo

